

# Amniotic Fluid Embolism During Emergent Cesarean Section at 25 Weeks of Gestation: A Case Report

**Khalid Guelzim<sup>1</sup>, Youssef Benabdejlil<sup>1</sup>, Adil Chennana<sup>1</sup>, Mohammed Moutaouakil<sup>2</sup>, Adil Boudhas<sup>3</sup>, Jaouad Kouach<sup>1</sup>, Mohammed Oukabli<sup>3</sup>, Chafiq Haimeur<sup>2</sup>, Driss Moussaoui<sup>1</sup>, Mohammed Dehayni<sup>1</sup>**

<sup>1</sup>Department of Gynecology-Obstetric - Military Training Hospital Med V, Rabat, Morocco

<sup>2</sup>Department of Anesthesiology and Critical Care, Military Training Hospital Med V, Rabat, Morocco

<sup>3</sup>Department of Pathological Anatomy, Military Training Hospital Med V, Rabat, Morocco

## Email address:

guel.kha@hotmail.com (K. Guelzim), Youssefbenabdejlil@gmail.com (Y. Benabdejlil), chennana.ad@gmail.com (A. Chennana), medoffmed@gmail.com (M. Moutaouakil), adilanapath@gmail.com (A. Boudhas), kouach\_jaouad@yahoo.fr (J. Kouach), m.oukabli@gmail.com (M. Oukabli), chafiqhaimeur@gmail.com (C. Haimeur), Moussaouidriss@yahoo.fr (D. Moussaoui), Mohamedehayni@gmail.com (M. Deyahni)

## To cite this article:

Khalid Guelzim, Youssef Benabdejlil, Adil Chennana, Mohammed Moutaouakil, Adil Boudhas, Jaouad Kouach, Mohammed Oukabli, Chafiq Haimeur, Driss Moussaoui, Mohammed Dehayni. Amniotic Fluid Embolism During Emergent Cesarean Section at 25 Weeks of Gestation: A Case Report. *Journal of Gynecology and Obstetrics*. Vol. 3, No. 4, 2015, pp. 77-82. doi: 10.11648/j.jgo.20150304.12

---

**Abstract:** Amniotic fluid embolism (AFE) is a rare but fatal obstetric emergency, characterized by sudden cardiovascular collapse, dyspnea or respiratory arrest and altered mentality, disseminated intravascular coagulation (DIC). It can lead to severe maternal morbidity and mortality, but the prediction of its occurrence and treatment are very difficult. We report a case of AFE during emergent Cesarean section at 25 weeks of gestation for high vaginal bleeding, caused by placenta praevia totally recovered, in a 36 years old woman having a history of two c-section and carrying bichorial diamniotic twin pregnancy. Sudden dyspnea, hypotension, signs of pulmonary edema and DIC were developed during Cesarean section, and cardiac arrest followed after these events. The course of these events was so rapid and catastrophic, which was consistent with AFE and disseminated intravascular coagulation (DIC). Thus, we report this case precisely and review pathophysiology, diagnosis, treatment of AFE by referring to up-to-date literatures.

**Keywords:** Complications, Amniotic Fluid Embolism, Cardiac Arrest, Surgery, Cesarean Section

---

## 1. Introduction

Amniotic fluid embolism (AFE) is a rare but fatal obstetric emergency. Though rare, it has high maternal morbidity and mortality and is the first cause of maternal death with the varying incidence of 1/8,000-1/15,200 [1]. Once it occurs, hypotension and fetal distress take place in all the parturient women, and followed by pulmonary edema, acute respiratory distress syndrome (ARDS), and bleeding due to hemostatic disorder, eventually leading to cardiac arrest [2]. The major factors of the clinical results of amniotic fluid embolism are anaphylaxis, vascular occlusion by particulate matters, vasoconstriction by prostaglandin or others, and disseminated intravascular coagulation [3,4]. Amniotic fluid embolism usually occurs during parturition at the terminal stage of pregnancy or Cesarean section, but it was reported that amniotic fluid embolism also took place during the dilatation

and curettage of missed abortion patients at the second stage of pregnancy [5] and during the cervical suture removal to prevent abortion by incompetent cervix [6]. The diagnosis of amniotic fluid embolism is done clinically and other diseases that should be differentially diagnosed need to be basically excluded. The differential diagnosis includes pre-eclamptic toxemia/pregnancy-induced hypertension, anaphylaxis and pulmonary embolism. There is no diagnostic test for AFE; the finding of foetal elements in the maternal circulation is non-specific. Historically, AFE was thought to induce cardiovascular collapse by mechanical obstruction of the pulmonary circulation. It is now thought that a combination of left ventricular dysfunction and acute lung injury occur, with activation of several of the clotting factors. An immunological basis for these effects is postulated. There is no specific therapy and treatment is supportive. The mortality of the condition remains high. We have experienced amniotic

fluid embolism and cardiac arrest that took place during an emergent Cesarean section due to high metrorrhagia on placenta praevia totally recovered in the second trimester of pregnancy in a 36 years old patient with a history of two Cesarean section and carrying twin pregnancy. The patient

died after 12 hours of intensive health care. Thus, we report the case herein in reference with the related literature.

## 2. Case History



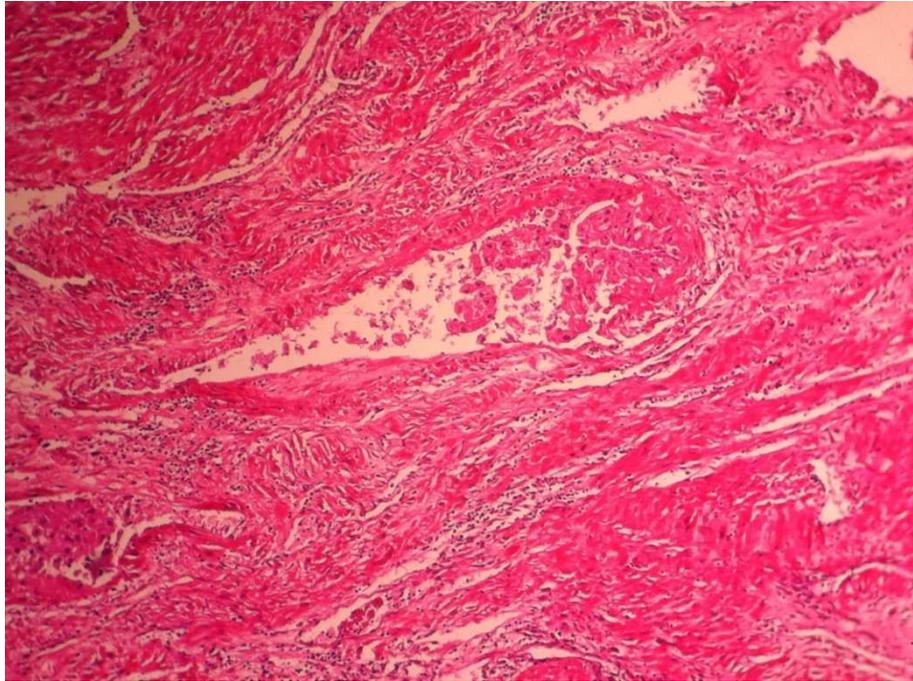

*Figure 1. Standard staining HE GX20: Vascular wall light filled by trophoblast cells.*



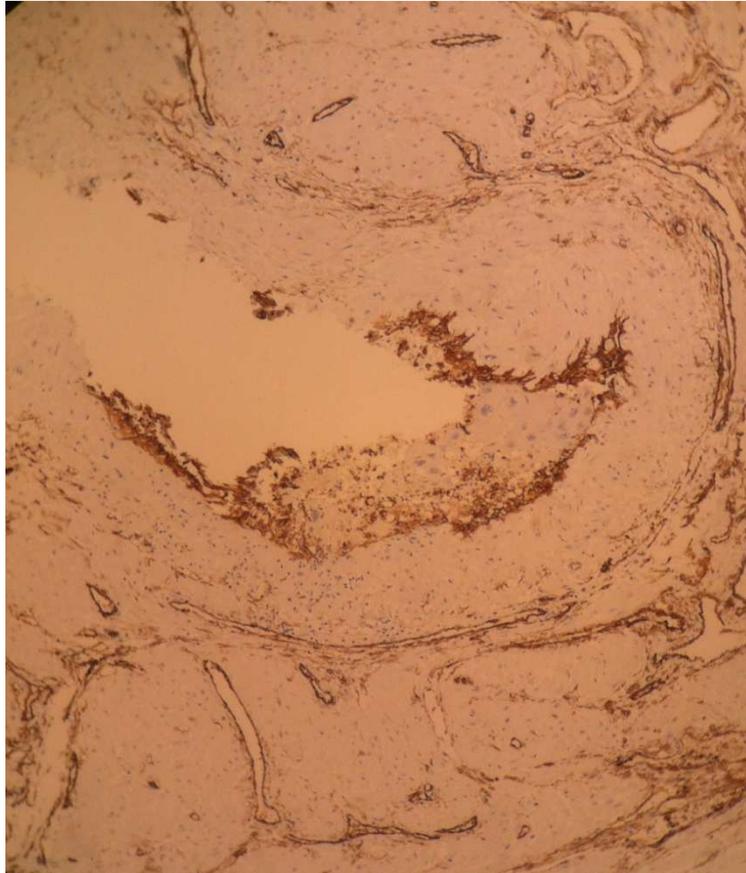

*Figure 2. Immunocytochemistry: Positivity for anti body CD34+ of endothelial cells with emboli made of trophoblast cells.*

Our case is about a 36-year-old woman, Gravida 3 Para 2, with a history of two Cesarean section. Her actual pregnancy was a bichorial diamniotic twin pregnancy. The woman was admitted to our service at 24 weeks of gestation for vaginal bleeding. The diagnosis was a posterior placenta praevia totally recovered. She received tocolysis with calcic inhibitor. The vital signs were normal at the time of hospitalization. The results of the blood test and urinalysis were all normal. Fetal movement were well perceived by the patient. After one week, she presented a high vaginal bleeding. Blood test revealed an anemia with 5,6g/dl of hemoglobin. Tocolysis was stopped and an emergent Cesarean section was decided for maternal safety with transfusion of 4 packed red blood cells. The vital signs that were measured by the electrocardiography, pulse oximetry, and the automated blood pressure device at the operation room were 120 mmHg of systolic blood pressure, 80 mmHg of diastolic blood pressure, 90 of heart rate, and 94% of oxygen saturation. Spinal anesthesia was decided. Five minutes after the fetus was delivered, the blood pressure was decreased to 60/40 mmHg, the oxygen saturation to 65%, and the heart rate to 60/min. Although dobutamine and norepinephrine were injected since heart failure was suspected, pulseless electrical activity (PEA) was found and the operation was suspended temporarily to carry out cardiopulmonary resuscitation. After the injection of epinephrine 1 mg and atropine 0.5 mg with continued thoracic compression, the sinus rhythm was recovered and the vital signs were increased to the blood pressure of 160/80 mmHg, oxygen saturation of 95%, and heart rate of 120/min. With the continuous intravenous injection of norepinephrine, as well as dopamine and dobutamine, a central vein catheter was inserted through the right internal jugular vein and an arterial catheter through the left femoral artery. Although the operation was then resumed, a severe hemorrhage was found and the blood pressure was reduced to 60/40 mmHg and the oxygen saturation to 80% at the end of the operation. The results of the arterial blood gas study at that moment were pH 7.154, PaO<sub>2</sub> 63.5 mmHg, PaCO<sub>2</sub> 57.5 mmHg, bicarbonate 19.8 mmol/L, and oxygen saturation 85.1%, which indicated a serious respiratory and metabolic acidosis and hypoxia. An electrolyte disorder was also observed as the ionized calcium concentration was 0.6 mmol/L and that of the potassium was 5.78 mmol/L. Bicarbonate was injected to correct the acidosis and the 50% dextrose in water (D/W) solution to which CaCl<sub>2</sub> 600 mg and insulin were added was also injected. In addition, pentaspan and normal saline were continuously injected through the central vein. Since the possibility of hemorrhage by coagulation disorder, not the surgical hemorrhage, could not be excluded, the packed red blood cells and the fresh frozen plasma were transfused, too. Although the blood test related with disseminated intravascular coagulation (DIC) was carried out during the operation (bleeding time, prothrombin time, activated prothrombin time, antithrombin III, fibrinogen, D-dimer, and fibrinogen degradation product), the results could not be obtained because of coagulation of the blood sample. Then a

subtotal interadnexiel hysterectomy was performed. Even after the finish of the operation, the low blood pressure was maintained and the patient returned to the PEA state. Cardiopulmonary resuscitation was performed and epinephrine 1 mg and atropine 0.5 mg were injected 2 times for each. After the patient was recovered to the sinus rhythm, she was moved to the intensive care unit. The total operation duration was 1 hour; the urination was 100 ml; the blood loss was 1,000 ml; the injected fluid was 1,850 ml; and the transfused blood was 1,500 ml. More than 2,500 ml of secretion was discharged through the endotracheal tube and it spouted out continuously even in the intensive care unit. Heart failure took place once again and cardiopulmonary resuscitation was performed continuously. However, the blood pressure was dropped to 53/30-40/20 mmHg, the heart rate to 20-30/min, and the oxygen saturation to 50-60%. The complete heart failure was continued as the patient's status did not become any better, and the patient showed no response to the medications. Though the cardiac compression was continually carried out, the patient died after 3 hours. Microscopic examination of the hysterectomy piece showed a vascular wall of a fill light trophoblast cells (Figure 1). Additional immunohistochemical studies showed positivity for anti-CD34 of endothelial cells with emboli made of trophoblast cells (Figure 2).

### 3. Discussion

Amniotic fluid embolism is a fatal syndrome that takes place during pregnancy or during or after delivery. Amniotic fluid embolism was firstly described in 1926 [1], and it was recognized as a syndrome by Steiner and Lushburgh [2] as fetal debris were found within the pulmonary blood vessels of the parturient women who died during labor by similar clinical characteristics. Although it was reported that the incident rate was 1 out of 8,000-15,200 live births [3] and the mortality was in the range of 61-86% [3,4], the mortality was decreased to 13.3-44.0% according to a recent study. It is thought that this trend may be because the diagnosis and treatment have been advanced and only fatal cases were reported selectively. Amniotic fluid embolism holds 5-15% of the overall causes of maternity deaths, and it leaves permanent neurological damage to 61% of the parturient women and 50% of the newborn children [4]. Many have been known as the risk factors of amniotic fluid embolism, but parturient women over the age of 35, Cesarean section, forceps and fetal suction, placenta previa, abruptio placentae, eclampsia, and fetal distress syndrome were verified as the risk factors by a large scale research that was carried out recently although the correlation among them has not been understood clearly [7]. The major clinical characteristics include cardiovascular collapse accompanied by severe hypotension and arrhythmia, cyanosis, respiratory distress, pulmonary edema or acute respiratory failure syndrome, respiratory arrest, consciousness fluctuation, and massive hemorrhage by DIC. Among these, the incidents of

hypotension, respiratory failure, and cyanosis is almost 100%. The major causes of maternal death are cardiac arrest, massive hemorrhage by DIC, acute respiratory failure syndrome, and multiple organs dysfunction. According to the report by Lewis [8], 11 of the 17 parturient women who had experienced amniotic fluid embolism complained of prodromal symptoms such as dyspnea, chest pain, chilliness, restlessness, the feeling of being pierced by a pin, nausea and vomiting. The time interval between the observations of these symptoms to the women's collapse varied, ranging from several minutes to 4 hours. In this case report, even though the parturient woman showed the symptom of dry coughing from the morning of the operation day onwards, it was not very severe and no other specific symptom was observed. The causes of the prophase hypoxia, which is the most representative clinical characteristic of amniotic fluid embolism, are severe ventilation-perfusion mismatch by pulmonary vasoconstriction and bronchospasm, and those of the anaphase hypoxia include pulmonary edema by left ventricular failure and nonpsychogenic pulmonary edema that is related to the increase of the capillary permeability. Suchlike hypoxia may be the cause of heart failure and neurologic damage. The parturient woman in this case report showed an oxygen saturation of 94% at the time of entering the operation room, which might have been the indication of hypoxia that occurred already, rather than the error by hypothermia. In addition, from the chest radiograph taken in the operation room after the fetus was delivered, severe pulmonary edema at both lungs and normal central venous pressure were found, though the pulmonary arterial pressure was not measured. Thus, it is assumed that the hypoxia might have been caused by pulmonary edema due to the left ventricular failure or the increase of the pulmonary capillary permeability, rather than by the pulmonary vasoconstriction at the initial stage. The acute cardiovascular collapse can be explained by the biphasic model suggested by Clark [9]. Right ventricular failure can take place at the initial stage by the pulmonary vasoconstriction and pulmonary hypertension due to the secretion of endogenous mediators, which was proved in a number of reports. Shechtman *et al.* [10] reported that acute right ventricular failure accompanied by severe pulmonary hypertension, left deviation of the atrial, and ventricular septum was found from the transesophageal echocardiography performed within 30 minutes after the occurrence of amniotic fluid embolism. A large amount of ascites was also found after the laparotomy in our case, which is thought to be the secondary result of the right ventricular failure. As the operation moved on to the anaphase, the pulmonary hypertension did not continue, but it was shifted to left ventricular failure, which might have been caused mainly by the decreased filling of the left ventricle following the enlargement of the right ventricular enlargement. Other causes of myocardial failure that are known include myocardial ischemia due to hypoxia, decreased blood flow in coronary artery due to decreased cardiac output, and direct myocardial depression by the substances in amniotic fluid such as endothelin. The blood

pressure of the parturient woman in our report was decreased after the spinal anesthesia, which could have resulted from the high level of sensory block to the T4 spine, but it could be probably because of the decrease of the general vascular resistance following the left ventricular failure. DIC is also one of the factors that can cause hypovolemic shock, and it is found in 50% of the parturient women with amniotic fluid embolism. The mechanism of DIC is not clear, but it is known by a previous animal experiment that amniotic fluid is related to the thromboplastin-like effect, platelet aggregation, and the activation of complement reaction. In addition, Lockwood *et al.* [11] discovered a large amount of tissue factors in amniotic fluid and explained the triggering of blood coagulation and consumptive coagulopathy caused by the activation of extrinsic pathway and factor X. DIC, which is clinically characterized by continuous blood loss, can take place in any stage of amniotic fluid embolism, from the initial stage to the terminal stage. In this case report, the heart was temporarily recovered by the cardiopulmonary resuscitation after the cardiac arrest, but the prognosis could become worse as hypovolemic shock took place due to the DIC afterward. In conclusion, the main causes of the maternal death of the parturient woman are thought to be the hypotension by the combined effect of the left ventricular failure, the decrease of the general vascular resistance due to the spinal anesthesia and continued blood loss by DIC, and pulmonary failure by the severe pulmonary edema. The etiology of amniotic fluid embolism is not clear yet. The pathway of amniotic fluid influx to the maternal circulatory system includes the uterine cervical vein, damaged uterine site, and placental site. In early studies, pulmonary vascular occlusion was considered as the main etiology of amniotic fluid embolism, but various clinical characteristics of amniotic fluid embolism were hardly explained by the mechanism and it was not verified by animal experiment [12], implying that there might be another mechanism rather than the mechanical occlusion. Hammerschmidt *et al.* [13] mentioned that activation of complements and granulocytes caused the pulmonary vascular occlusion. Now, the secretion of primary or secondary endogenous mediators following the amniotic fluid inflow to the maternal circulatory system is considered as the major etiology of amniotic fluid embolism based on several reports. The known mediators include histamine, bradykinin, endothelin, leukotriene, and arachidonic acid metabolites. These immunological factors can be supported by the fact that amniotic fluid embolism is found more frequently among the parturient women who have conceived a male fetus and with the history of drug allergy. Amniotic fluid embolism is diagnosed clinically after excluding other diagnoses. In other words, amniotic fluid embolism can be strongly suspected in a pregnant woman or a puerperal woman, immediately after the delivery, with cardiovascular collapse as well as respiratory failure, DIC, and convulsion, excluding anaphylaxis, septicemia, pulmonary embolism, myocardial infarction, perinatal cardiomyopathy, and hemorrhagic shock (atony, uterine rupture, and abruptio placentae). Blood test, chest

radiography and echocardiography can help, but they are nonspecific. Although in many studies amniotic fluid tissue was found in the blood aspirated at the terminal of the pulmonary artery catheter installed in parturient women who were diagnosed as having amniotic fluid embolism [14], the amniotic fluid tissue was found in only about 50% of the parturient women in the study of Clark et al. [4], as well as in other studies. Moreover, the component of amniotic fluid is also found among the women who do not have amniotic fluid embolism or the women who are not pregnant. Hence, that a component of amniotic fluid is found in a maternal circulatory system does not necessarily mean that amniotic fluid embolism has occurred. However, the probability of amniotic fluid embolism is increased in the case where there are the clinical characteristics that suggest amniotic fluid embolism. Also, in the parturient woman in this case, the diagnosability was increased since a great amount of amniotic fluid component was found in the pulmonary blood vessels, as well as the clinical characteristics of amniotic fluid embolism. Beside this, another known method of amniotic fluid embolism diagnosis is to measure zinc coproporphrin, sialyl Tn antigen, tryptase, and complement factors in the peripheral blood of a parturient woman, but more research is required for it. The treatment is performed symptomatically depending on the symptoms of the patient and the basic direction of the treatment is maintenance of the appropriate oxygenation level and blood pressure, and correction of the coagulopathy. Firstly, for the hypoxia, tracheal intubation should be immediately carried out and positive-pressure ventilation with oxygen of high concentration should be performed so as to maintain the oxygen saturation higher than 90%. For the hypotension and the shock, the preload should be increased by means of rapid injection of a crystalloid solution. Since an overdose of fluid can worsen the heart failure at this time, it is helpful to monitor by means of pulmonary catheter or electrocardiography. In the case of a serious hypotension which does not respond to a fluid treatment, vasopressors such as norepinephrine or cardiac inotropic agents such as dopamine, dobutamine, and milrinone can be used. When a large amount of hemorrhage occurs due to DIC, packed red blood cells should be primarily transfused to supply oxygen to the tissue appropriately. Platelets, fresh frozen plasma, and cryoprecipitate also need to be transfused. Among them, cryoprecipitate has been known to help the patient to recover the cardiopulmonary and hematological state rapidly by enhancing the removal of antigenic and toxic substances such as amniotic fluid since it contains fibronectin. When cardiopulmonary arrest takes places during the clinical course, cardiopulmonary resuscitation should be immediately carried out and cesarean section should be performed as early as possible in order to improve the prognosis of the parturient woman and the fetus. Since the gravid uterus represses the venous return by the aortocaval compression, quick delivery of the fetus makes the cardiopulmonary resuscitation more effective. In addition to these, other treatments are available including aprotinin, serine proteinase inhibitor,

cardiopulmonary bypass, pulmonary embolectomy, hemofiltration, and inhalation of nitric oxide gas, etc. Recently, a case where extracorporeal membrane oxygenation showed a good result in a parturient woman with amniotic fluid embolism who had a cardiac arrest was reported, and it was newly suggested as a treatment [15].

## 4. Conclusion

As experienced in this case, amniotic fluid embolism is rare, but it is a rapidly developing, fatal disease. However, this disease is hard to diagnose in its onset, and the treatment is still difficult. Thus, a prompt and positive treatment should be carried out if there is a parturient woman in whom a sudden cardiopulmonary collapse, respiratory failure, and hemorrhage are found. Particularly when cardiac arrest takes place, cardiopulmonary resuscitation should be carried out immediately and the fetus should be delivered at the same time in order to improve the prognosis of the parturient woman and the fetus. It must be noted that even after the parturient woman has recovered from the cardiac arrest, neurologic damage caused by hypoxia can still take place.

---

## References

- [1] Meyer J. Embolia pulmonar amnio caseosa. *Bras Med.* 1996;2:301.
- [2] Steiner P, Luschbaugh C. Maternal pulmonary emboli by amniotic fluid. *JAMA.* 1991;117:1245–1254.
- [3] Morgan M. Amniotic fluid embolism. *Anaesthesia.* 1989;34:20–32.
- [4] Clark SL, Hankins GD, Dudley DA, Dildy GA, Porter TF. Amniotic fluid embolism: analysis of the national registry. *Am J Obstet Gynecol.* 1995;172:1158–1169.
- [5] Kim BI, Paek SH, Rho WS, Lee SP, Cho SK, Lee SH. Amniotic fluid embolism during dilatation and curettage in a second trimester missed aborted pregnant patient. *Korean J Anesthesiol.* 1997;33:778–783.
- [6] Haines J, Wilkes RG. Non-fatal amniotic fluid embolism after cervical suture removal. *Br J Anaesth.* 2003;90:244–247.
- [7] Abenhaim HA, Azoulay L, Kramer MS, Leduc L. Incidence and risk factors of amniotic fluid embolisms: a population-based study on 3 million births in the United States. *Am J Obstet Gynecol.* 2008;199:49.e1–49.e8.
- [8] Lewis G. The confidential enquiry into maternal and child health (CEMACH) The seventh report on confidential enquiries into maternal deaths in the United Kingdom. London: CEMACH; 2007. Saving mothers' lives: reviewing maternal deaths to make motherhood safer--2002-2005.
- [9] Clark SL. New concepts of amniotic fluid embolism: a review. *Obstet Gynecol Surv.* 1990;45:360–368.
- [10] Shechtman M, Ziser A, Markovits R, Rozenberg B. Amniotic fluid embolism: early findings of transesophageal echocardiography. *Anesth Analg.* 1999;89:1456–1458.

- [11] Lockwood CJ, Bach R, Guha A, Zhou XD, Miller WA, Nemerson Y. Amniotic fluid contains tissue factor, a potent initiator of coagulation. *Am J Obstet Gynecol.* 1991;165:1335–1341.
- [12] Stolte L, van Kessel H, Seelen J, Eskes T, Wagatsuma T. Failure to produce the syndrome of amniotic fluid embolism by infusion of amniotic fluid and meconium into monkeys. *Am J Obstet Gynecol.* 1967;98:694–697.
- [13] Hammerschmidt DE, Ogburn PL, Williams JE. Amniotic fluid activates complement. A role in amniotic fluid embolism syndrome? *J Lab Clin Med.* 1984;104:901–907.
- [14] Resnik R, Swartz WH, Plumer MH, Benirschke K, Stratthaus ME. Amniotic fluid embolism with survival. *Obstet Gynecol.* 1976;47:295–298.
- [15] 15. Ho CH, Chen KB, Liu SK, Liu YF, Cheng HC, Wu RC. Early application of extracorporeal membrane oxygenation in a patient with amniotic fluid embolism. *Acta Anaesthesiol Taiwan.* 2009;47:99–102.